

# Royal Brompton and Harefield hospitals



# **Clinical Guidance**

# Paediatric Critical Care: Total Anomalous Pulmonary Venous Drainage (TAPVD)

# **Summary**

This is for staff to use to provide guidance regarding the diagnosis, management and perioperative care of TAPVD.

Document Detail		
Document type	Clinical Guideline	
Document name	Paediatric Critical Care: Total Anomalous Pulmonary Venous Drainage (TAPVD)	
Document location	GTi & Evelina London website	
Version	V2.0	
Effective from	25 May 2023	
Review date	31 May 2026	
Owner	Head of Service, PICU	
Author(s)	Jenny Budd/ Jon Lillie/Shelley Riphagen ECLH PICU Mariana Miranda/ Nitin Shastri/Lidia Casanueva RBH PICU	
Approved by, date	Evelina and RBH Site PICU teams Paediatric Clinical Guidelines Committee, 10 May 2023	
Superseded documents	V1.0	
Related documents		
Keywords	Cardiac, TAPVD, Total, anomalous, pulmonary, venous, drainage, TAPV, snowman, snowstorm, Evelina, child, Paediatric, intensive, STRS, Retrieval, critical care, PICU	
Relevant external law, regulation, standards		

This clinical guideline has been produced by the South Thames Retrieval Service (STRS) at Evelina London for nurses, doctors and ambulance staff to refer to in the emergency care of critically ill children.

This guideline represents the views of STRS and was produced after careful consideration of available evidence in conjunction with clinical expertise and experience. The guidance does not override the individual responsibility of healthcare professionals to make decisions appropriate to the circumstances of the individual patient.

### Glossary:

MAS = meconium aspiration syndrome

PPHN = persistent pulmonary hypertension of the newborn

PEEP = positive end expiratory pressure

CXR = chest x-ray

CVS = cardiovascular system RAI = right atrial isomerism

Change History		
Date	Change details, since approval	Approved by
03/23	Description expanded to reflect RBH guideline. Guidance agreed with RBH PICU team. Cardiac CT added.	RBH, PGC

### Paediatric Critical Care

# Total Anomalous Pulmonary Venous Drainage (TAPVD also referred to as TAPVR/C)

### Presentation:

Obstructed TAPVD may present in 1st hours of life

- Frequently undiagnosed lesion on antenatal scans
- Baby may be compromised in utero, pass meconium during labour and be misdiagnosed as MAS/PPHN
- Profound cyanosis, tachypnoea, tachycardia, poor volume pulses, hepatomegaly
- Murmur not usually present
- Early recognition/ consideration essential Unobstructed- symptoms less severe
- Present first weeks/ months of life
- Failure to thrive, tachypnoea, recurrent chest infections, mild cyanosis, hepatomegaly.

#### **Emergency management:**

# Obstruction is surgical emergency: urgent cardiac referral & transfer to surgical centre

- Intravenous/ umbilical/ intraosseous access
- Intubate & ventilate for hypoxia & cardiac support
  - Sats often do not improve
- May require inotropes to support blood pressure
- Cautious aliquots of anaesthetic induction agents
- Peak pressure to achieve good chest movement. PEEP 5-10cm H<sub>2</sub>O.
- Dinoprostone (Prostaglandin E2): if no improvement, do not escalate>10 nanogram/kg/min
- Standard sedation with Morphine
- Unobstructed: Rarely clinical emergency. May need ventilation, CVS support & diuretics.

### Special investigations

- CXR: heart size = small to normal if obstructed as left ventricle empty
  - SVC widening in supracardiac TAPVD; "snowman". Diffuse pulmonary oedema. Interstitial oedema identified by diffuse reticular pattern- "Snowstorm". Pleural effusion/s may be present.
- ECG: RV enlargement /R axis deviation. Tall, peaked P waves (not specific)
- ↑pO₂ in UVC gas diagnostic of infracardiac TAPVD
- Echo +/- Cardiac CT to clarify anatomy

### Description:

Pulmonary veins (PV) do not return to L atrium: blood drains into R side of heart via systemic veins and then back to the L side via ASD/ VSD. If blood flow becomes obstructed the L side is underfilled and shock develops. Cyanosis is worsened by pulmonary oedema.

#### Classification

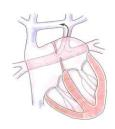

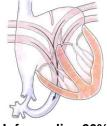

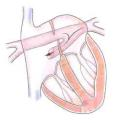

Sout h RETRIEVAL J

Supracardiac 49%
PV connect to
Superior vena
cava or innominate

Infracardiac 26% PV connect to hepatic or inferior vena cava

Cardiac 16% PV to coronary sinus to right atrium

Mixed 9%: Combination of above

Obstruction seen in 75% infra-cardiac & in 50% supra-cardiac lesions Obstruction develops or worsens over time

1/3 patients have no other cardiac anatomical defect

Frequently occurs with right atrial isomerism with asplenia, & heterotaxy

89% RAI associated with TAPVD

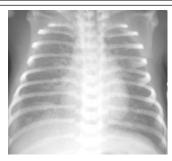

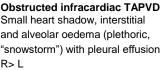

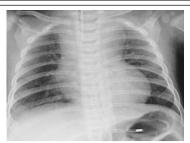

Supracardiac TAPVD
Dominant right sided cardiac shadow.
Enlarged mediastinum due to
supracardiac draining vein & enlarged
SVC. "Snowman". If obstructed,
"snowman in snowstorm". Plethoric
lungs fields.

## Peri-Operative management

**Obstructed**: (Low cardiac output state/shock)

- Needs urgent anatomical diagnosis-echo prior to emergency surgery. Urgent cross match.
- Proceed to definitive surgery. (ECMO considered on case by case discussion)
- **High risk surgical categories** <2.5kg, Evidence of in-utero pulmonary vein obstruction with restricted ASD (pleural effusions, ascites); Small left atrium, neonatal presentation with end organ dysfunction & profound cyanosis, hypoplastic pulmonary veins

### Unobstructed:

- Cardiac failure management
- Accurate delineation of pulmonary veins & abdominal anatomy, cardiac CT increasingly performed to confirm anatomy.
- Delayed surgical intervention with surveillance for obstruction

### Post op: Routine post cardiac surgical care in PICU

- Risk of pulmonary hypertensive crises ~50% so atrial communication should be left. Signs include ↓ETCO2, desaturation, hypotension & ↑CVP. Causes RV failure. Prevent & treat with high fiO2 (50-70%), minimal handling, sedation +/- muscle relaxation. Prime nitric oxide into ventilator circuit before return from theatre. Short term sildenafil may be required during NO wean. Potential for atrial arrhythmia due to surgical atriotomy
- High risk of organ dysfunction if obstructed- renal (dialysis), liver (glucose & coagulation) and delayed feeding (TPN)

#### **Outcome/ long term prognosis**

- Influenced by early recognition, timely intervention & severity of pulmonary hypertension post op.
- Long term morbidity due to progressive or recurrent pulmonary vein obstruction<sup>1</sup>. Recurrence risk 15-20%
  - Infracardiac & mixed at greatest risk. Incidence at anastomotic site may be reduced by surgical 'sutureless' technique.
  - Vessel hypoplasia hard to diagnose pre op. Intrinsic lack of venous growth remains challenging with 3 year survival ~60%²